



Report ID: Hemo Check-20260628002752 | Patient: PT-20260628002749 | Physician: Dr. Sharma | Scan: CT Scan

COMBINED AI ASSESSMENT

Low Blood Clot Risk

30.6% confidence

Scan model: 0.0% | Clinical model: 30.6% | Symptom score: 0.0%

Overall risk classification:	LOW
Overall confidence:	30.6%
Scan model contribution:	0.0%
Clinical model contribution:	30.6%
Symptom score contribution:	0.0%
Scan finding:	No Clot Detected
Scan confidence:	0.0%
Clinical risk level:	HIGH
Clinical confidence:	87.5%
Symptom severity:	NONE (0/100)
Urgency:	ROUTINE - annual review
Recommended follow-up:	12 months (routine checkup)

CT SCAN - IMAGING ANALYSIS

No Clot Detected

0.0% confidence

Scan type:	CT Scan	Confidence:	0.0%
Model:	EfficientNet-B0	Inference:	0.44s
Risk level:	LOW	Grad-CAM:	Generated

Grad-CAM Attention Heatmap



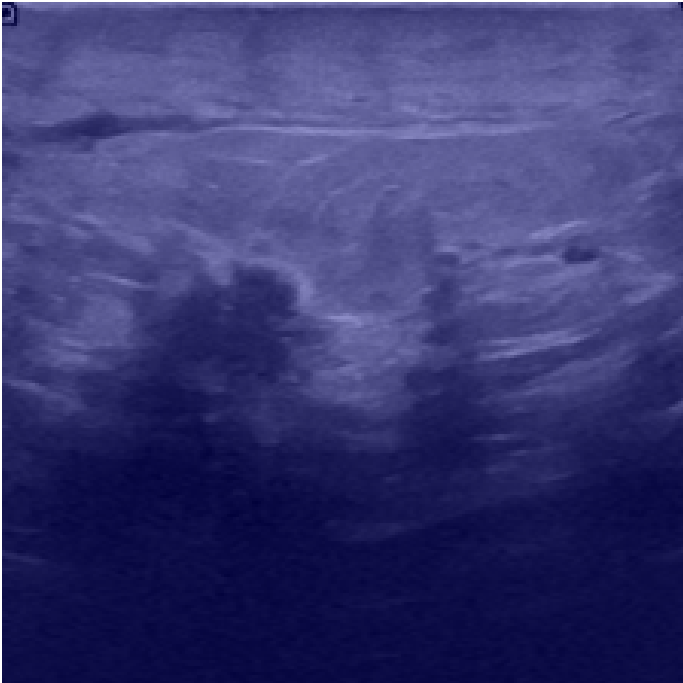

CLINICAL RISK ASSESSMENT

Clinical Risk: HIGH

87.5% confidence

Age:	55 years	Blood pressure:	120 mm Hg
Sex:	Male	Cholesterol:	200 mg/dl
BMI:	25.0	Max heart rate:	150 bpm
Smoking:	Never	ST depression:	1.0
Diabetes:	No	XGBoost prob.:	99.19999694824219%

Symptom severity score: **NONE (0/100)**

AI EXPLAINABILITY - SHAP FEATURE ANALYSIS

Red bars increase clot risk; blue bars reduce risk. Bar length = magnitude of impact on the prediction.



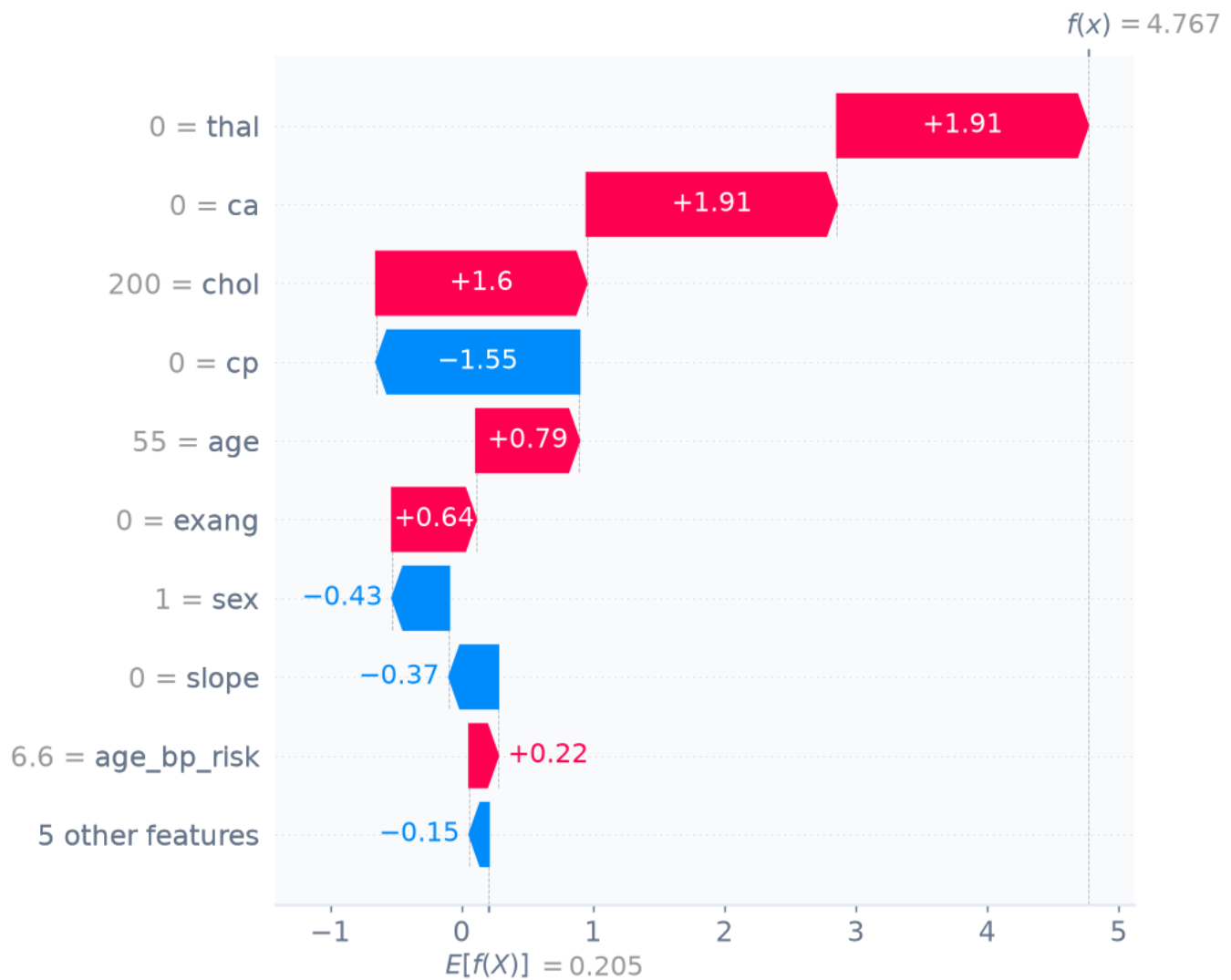

CLINICAL RECOMMENDATIONS

1. No significant pulmonary embolism indicators detected at this time.
2. Maintain healthy lifestyle and regular exercise.
3. Monitor blood pressure and cholesterol every 6 months.
4. Routine annual clinical review recommended.
5. Return if symptoms develop or worsen.

Urgency: **ROUTINE - annual review**

Follow-up: **12 months (routine checkup)**

DISCLAIMER

This report is generated by an AI system for educational and research purposes only. It does not constitute medical advice and must not be used for clinical diagnosis or treatment decisions. Always consult a qualified healthcare professional for medical evaluation.